REPRODUCTIVE PHYSIOLOGY

BY DR EDEBOR.

Urinary bladder Ductus deferens Pubis Prostatic urethra Urogenital diaphragm Membranus urethra Corpus cavernosum Corpus spongiosum Cavernous urethra Glans penis Prepuce External urethral orifice

Ureter

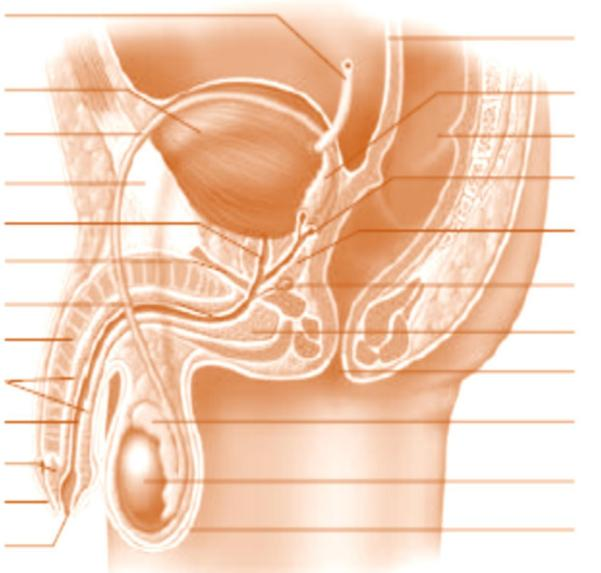

Peritoneum Seminal vesicle Rectum Ejaculatory duct Prostate gland Bulbourethral gland Bulb of penis Anus Epididymis Testis Scrotum

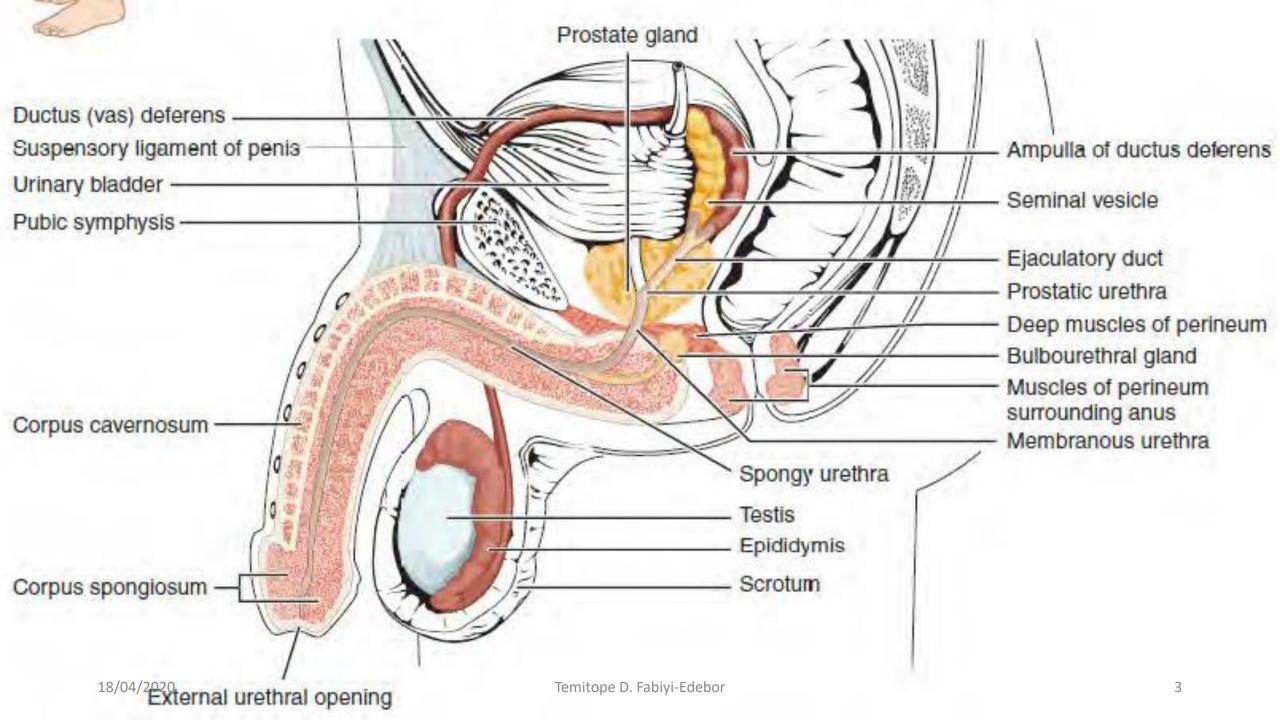

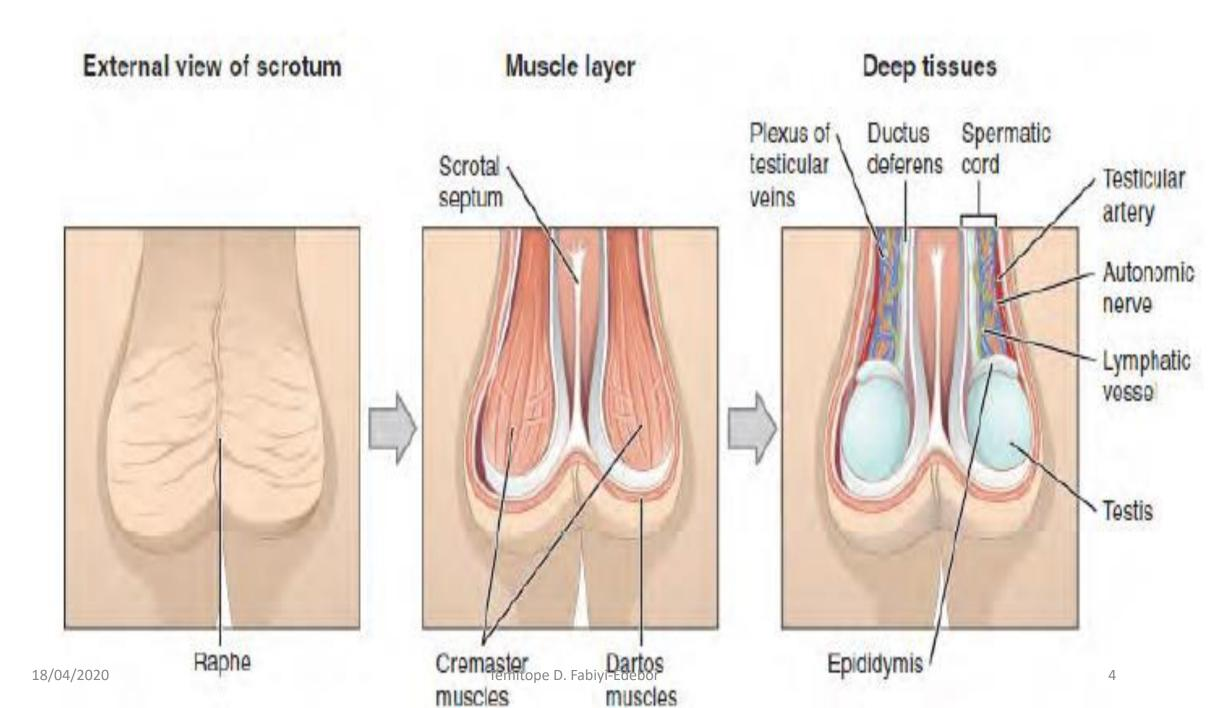

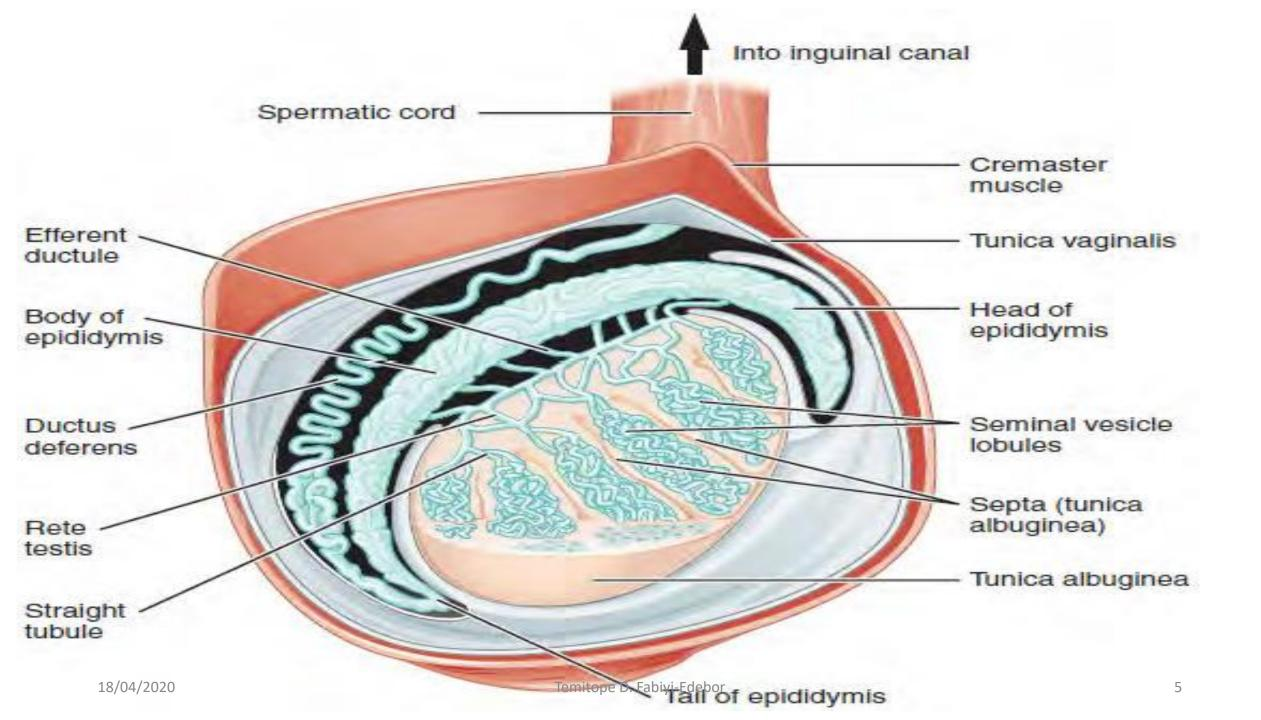

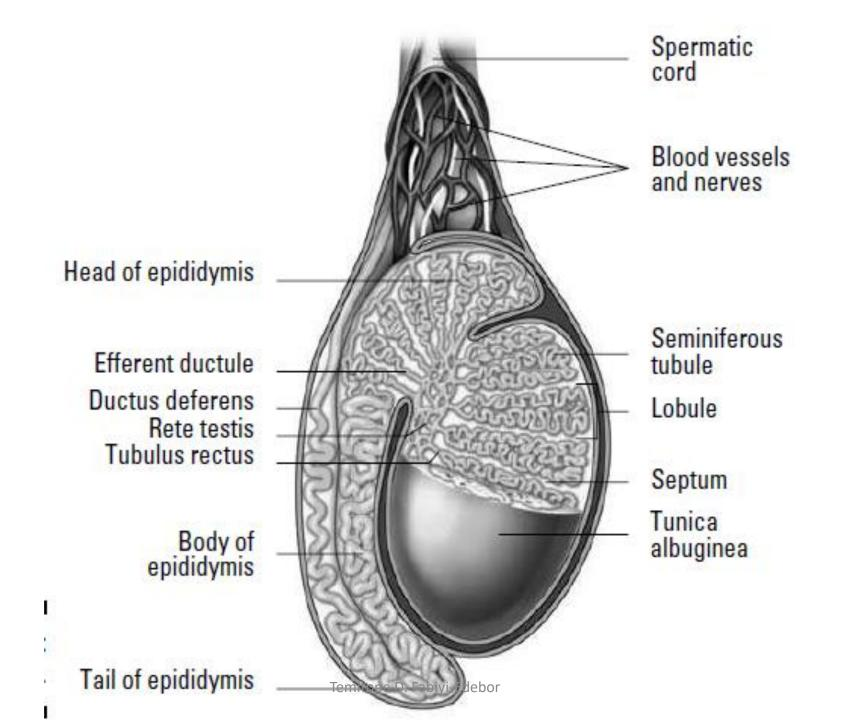

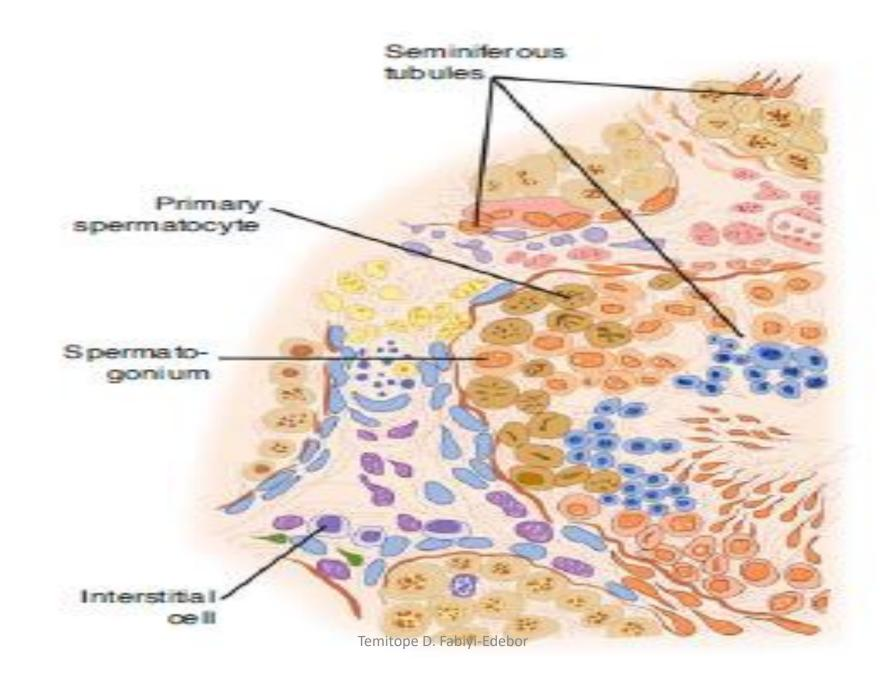

Functions of the male gonad (testes)

• The testes are made up of loops of convoluted seminiferous tubules, in the walls of which the spermatozoa are formed from the primitive germ cells and Sertoli cells (for spermatogenesis).

- Sertoli cells are glycogen containing and nourish the germ cells. They
 have tight junctions at the basal lamina which form a blood-testisbarrier that prevents many large molecules from passing to the
 lumen
- Blood-testes-barrier maintains fluid composition (androgens, estrogens, K+, inositol, glutamic & aspartic acids) in the lumen of the seminiferous tubules

18/04/2020

• The barrier also protects the germ cells from bloodborne noxious agents, prevents antigenic products of germ cell division and maturation from entering the circulation and generating an autoimmune response, and may help establish an osmotic gradient that facilitates movement of fluid into the tubular lumen.

 spermatozoa pass through the tail of the epididymis into the vas deferens through the ejaculatory ducts into the urethra in the body of the prostate at the time of ejaculation.

 Between the tubules in the testes are nests of cells containing lipid granules, the interstitial cells of Leydig, which secrete testosterone into the bloodstream.

18/04/2020

Spermatogenesis

- Orderly process of sperm formation from primitive germ cells
- Begins at puberty (adolescence)
- Spermatogonia, the primitive germ cells next to the basal lamina of the seminiferous tubules, mature into primary spermatocytes which undergo meiosis (46/2=23 chromosomes) to form secondary spermatocytes and spermatids. These stages are androgen-independent.
- Spermatids mature into spermatozoa (sperms) in Sertoli cells (androgen dependent).
- About 512 spermatids are formed from a single spermatogonium and 120million sperm are produced in both testes each day.
- The process takes 74 days for a mature sperm to be formed
- FSH and androgens maintain the gametogenic function of the testis
- FSH acts on the Sertoli cells to facilitate the last (androgen dependent) stages of spermatid maturation
- LH produces a high local concentration of androgen in the testes, and this maintains spermatogenesis

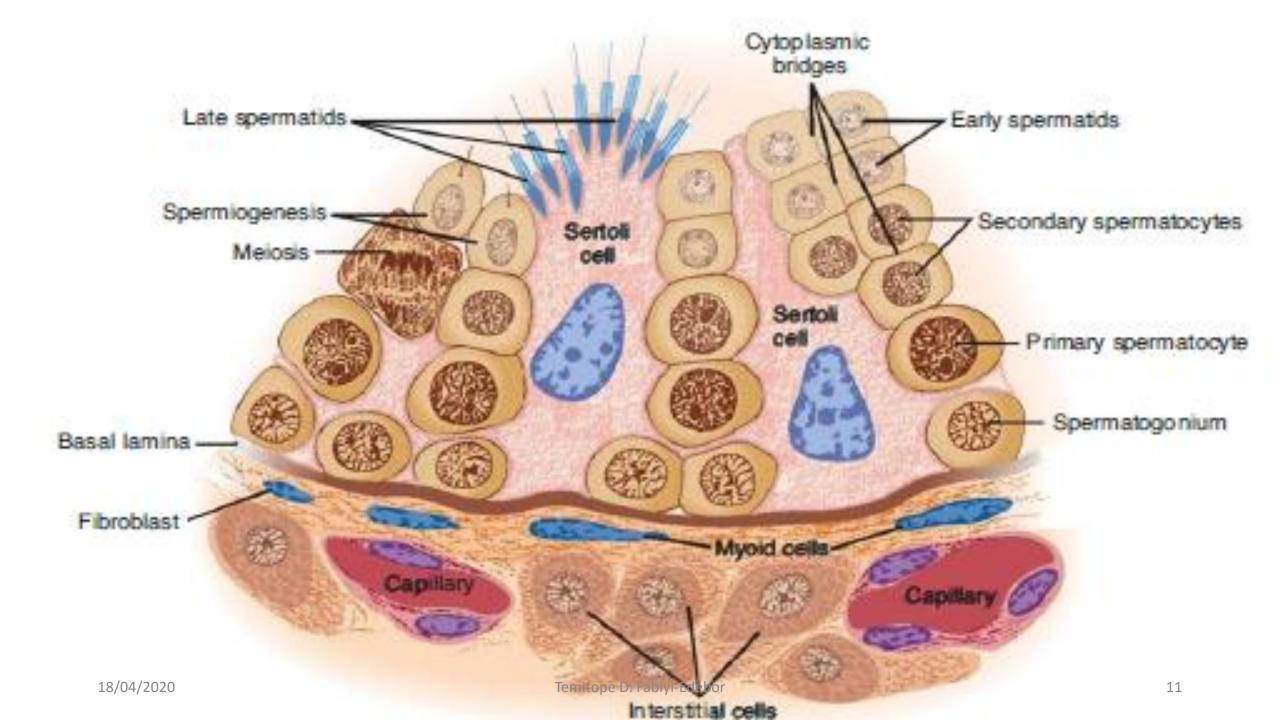

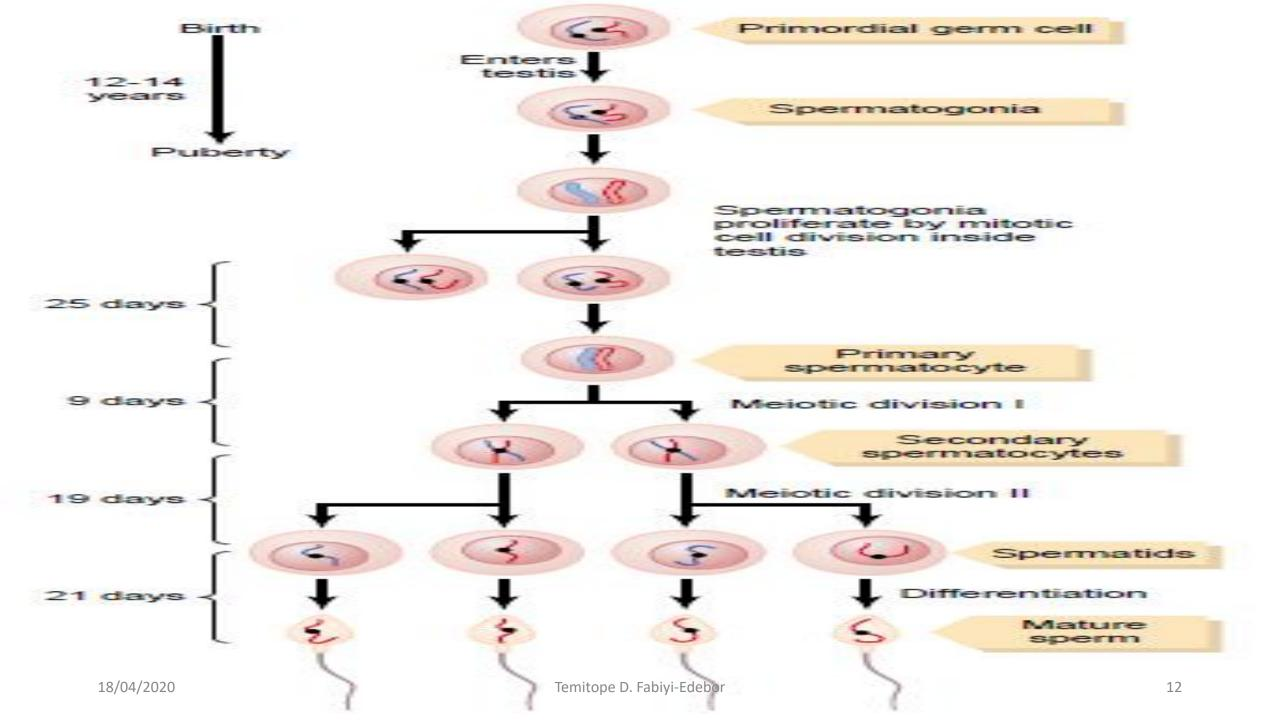

Hormonal Factors That Stimulate Spermatogenesis

- *Testosterone*, secreted by the *Leydig cells* in the interstitium of the testis, is essential for growth and division of the testicular germinal cells, which is the first stage in forming sperm
- *Luteinizing hormone* stimulates the Leydig cells to secrete testosterone.
- Follicle-stimulating hormone stimulates the Sertoli cells; without this stimulation, the conversion of the spermatids to sperm (the process of spermiogenesis) will not occur.
- *Estrogens*, formed from testosterone by the Sertoli cells when they are stimulated by follicle stimulating hormone, are probably also essential for spermiogenesis.
- Growth hormone specifically promotes early division of the spermatogonia themselves; in its absence, as in pituitary dwarfs, spermatogenesis is severely deficient or absent, thus causing infertility.

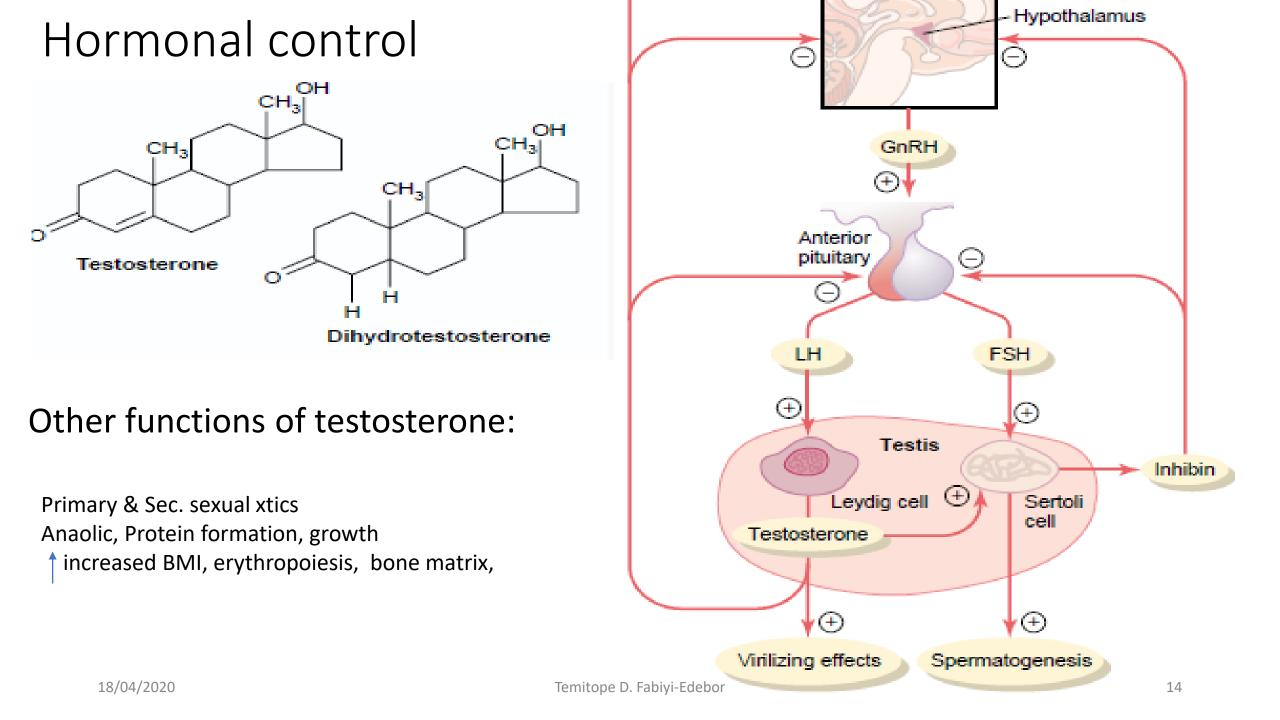

Spermatozoon

- HEAD nucleus with haploid [(22+ X) or (22+Y)] chromosomes, acrosome, enzymes such as hyaluronidase
- Middle piece Mitochondria rich
- Tail (*flagellum*) components: (1) a central skeleton constructed of 11 microtubules, collectively called the *axoneme*—the structure of this is similar to that of cilia (2) a thin cell membrane covering the axoneme; and (3) a collection of mitochondria surrounding the axoneme in the proximal portion of the tail provides energy for movement.
- Back-and-forth movement of the tail (flagellar movement) provides motility for the sperm.
- Normal sperm move in a fluid medium at a velocity of 1 to 4 mm/min. This allows them to move through the female genital tract in quest of the ovum.

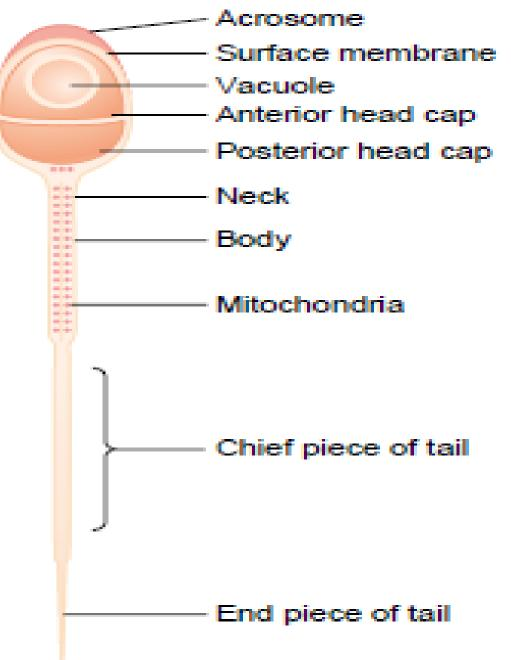

Sperm develop capability of motility in the epididymis but this ability is suppressed until after ejaculation

After ejaculation and in the female reproductive tract, the sperm become motile, a process called *maturation*.

In the female, the spermatozoa move up the uterus to the isthmus of the uterine tubes, where they slow down and undergo **capacitation (increased motility and acrosome breakdown).**

capacitated spermatozoa move rapidly to the tubal ampullas, where fertilization takes place

The activity of sperm is greatly enhanced in a neutral and slightly alkaline medium, as exists in the ejaculated semen

SEMEN

- composed of the fluid and sperm from the vas deferens (about 10 per cent of the total),
- fluid from the seminal vesicles (almost 60 per cent),
- fluid from the prostate gland (about 30 per cent), and
- small amounts from the mucous glands, especially the bulbourethral glands
- pH 7.35-7.5, colour white (opalescent), specific gravity 1.028,
- Life span Many weeks in the male genital duct, 1-2 days after ejaculation into the female, years when frozen.
- Sperm count: Average about 100 million/mL, with fewer than 20% abnormal forms
- Other components: Fructose (1.5-6.5 mg/mL), Phosphorylcholine, Ergothioneine, Ascorbic acid, Flavins, Prostaglandins, Spermine; Citric acid, Cholesterol, phospholipids, Fibrinolysin, fibrinogenase, Zinc, Acid phosphatase, Phosphate, Bicarbonate,Hyaluronidase

MALE ORGASM

- Stages of male sexual act: penile erection, emission and ejaculation.
- Erection is initiated by dilation of the arterioles of the penis. As the erectile tissue of the penis fills with blood, the veins are compressed, blocking outflow and adding to the turgor of the organ.
- The integrating centers in the lumbar segments of the spinal cord are activated by impulses in afferents from the genitalia and descending tracts that mediate erection in response to erotic psychologic stimuli.
- The efferent parasympathetic fibers are in the pelvic splanchnic nerves. They release vasodilators such as NO, Ach and VIP
- NO also relaxes the corpora cavernosa and corpus spongiosum (erectile smooth muscles) in the shaft of the penis

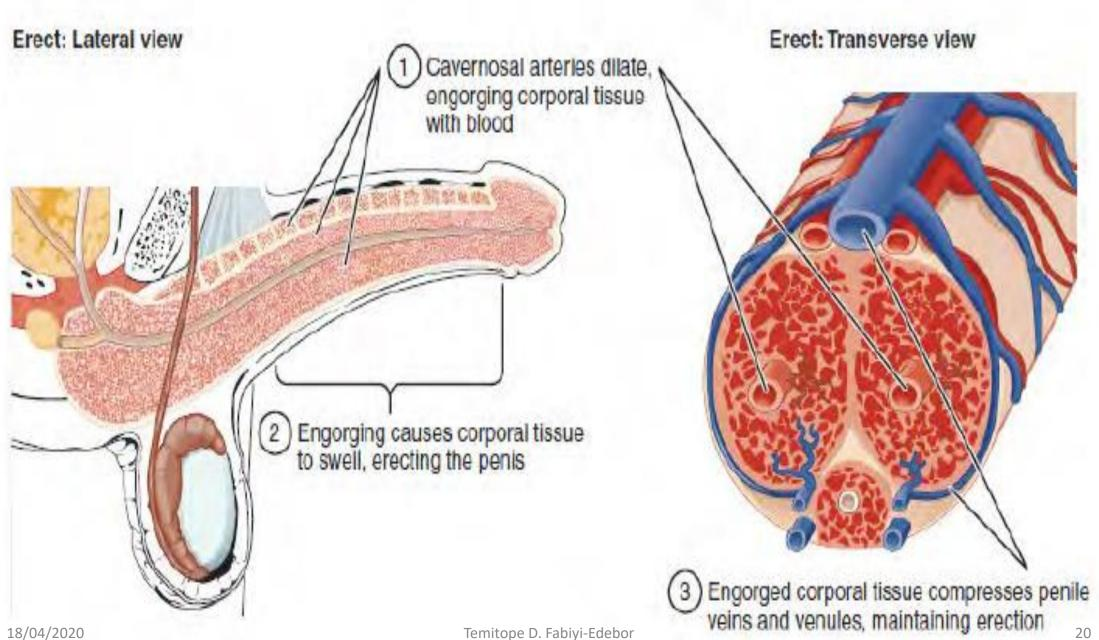

- Emission and ejaculation are the culmination of the male sexual act. When the sexual stimulus becomes extremely intense, the reflex centers of the spinal cord begin to emit *sympathetic impulses* that leave the cord at T-12 to L-2 and pass to the genital organs through the hypogastric and pelvic sympathetic nerve plexuses to initiate *emission*, the forerunner of ejaculation.
- Emission begins with contraction of the vas deferens to cause expulsion of sperm into the prostatic urethra. The muscular coat of the prostate gland contract followed by the seminal vesicles to expel prostatic and seminal fluid also into the urethra, forcing the sperm forward. All these fluids mix in the internal urethra with mucus already secreted by the bulbourethral glands to form the semen. The process to this point is *emission*.

- The filling of the internal urethra with semen elicits sensory signals that are transmitted through the pudendal nerves to the sacral regions of the cord, giving the feeling of sudden fullness in the internal genital organs.
- These sensory signals further excite rhythmical contraction of the internal genital organs and cause contraction of the ischiocavernosus and bulbocavernosus muscles that compress the bases of the penile erectile tissue.
- These effects together cause rhythmical, wavelike increases in pressure in the erectile tissue of the penis, genital ducts and urethra, which "ejaculate" the semen from the urethra to the exterior. This final process is called ejaculation.
- Ejaculation thus occurs as a result of sympathetic signals causing spasmodic contractions of the ischiocavernosus, bulbospongiosus and levator ani muscles.

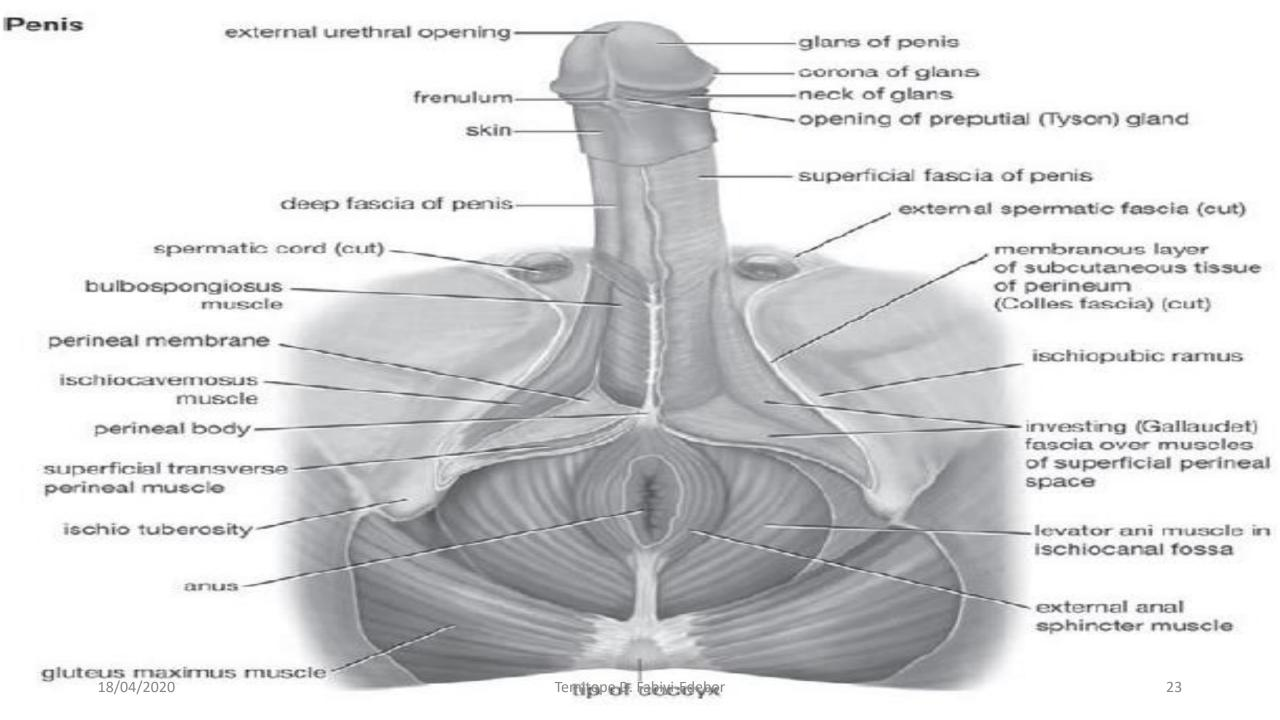

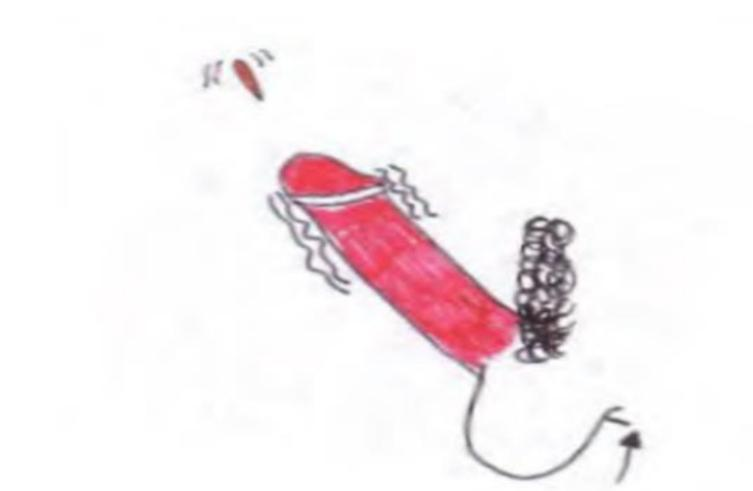

The correct sequence for the movement of sperm is:

a. Seminiferous tubules Tubuli recti Rete testis Epididymis Ductus deferens

Ejaculatory duct Urethra

b. Seminiferous tubules Tubuli recti Rete testis Ejaculatory duct Epididymis

Duct deferens Urethra

c. Epididymis Ejaculatory duct Tubuli recti Rete testis Seminiferous tubules

Ductus deferens Urethra

d. Seminiferous tubules Ejaculatory duct Tubuli recti Rete testis Epididymis

Ductus deferens Urethra

FEMALE REPRODUCTIVE SYSTEM

Female reproductive functions can be divided into two major phases:

- preparation of the female body for conception and pregnancy. This involves regular cyclic changes ovarian, menstrual and uterine cycles
- The period of pregnancy itself

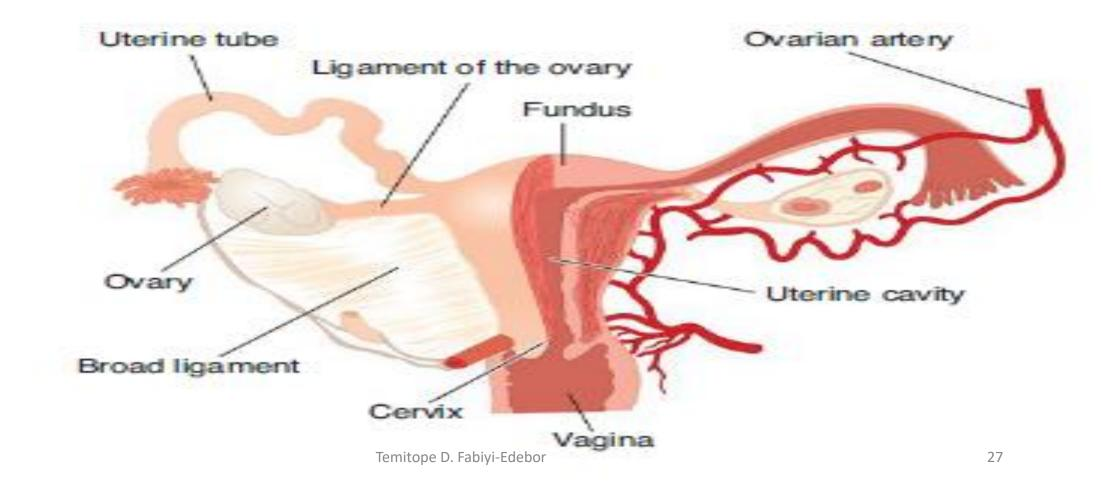

MENSTRUAL CYCLE

- endometrial cycle in the lining of the uterus. It is the series of changes in which the uterine lining is shed, rebuilds, and prepares for implantation.
- Stages/Phases of menstrual cycle
- (1) proliferation of the uterine endometrium (Proliferative/follicular/preovulatory phase);
- (2) development of secretory changes in the endometrium (Secretory or luteal phase);
- (3) desquamation of the endometrium, which is known as Menstruation (Menses phase)

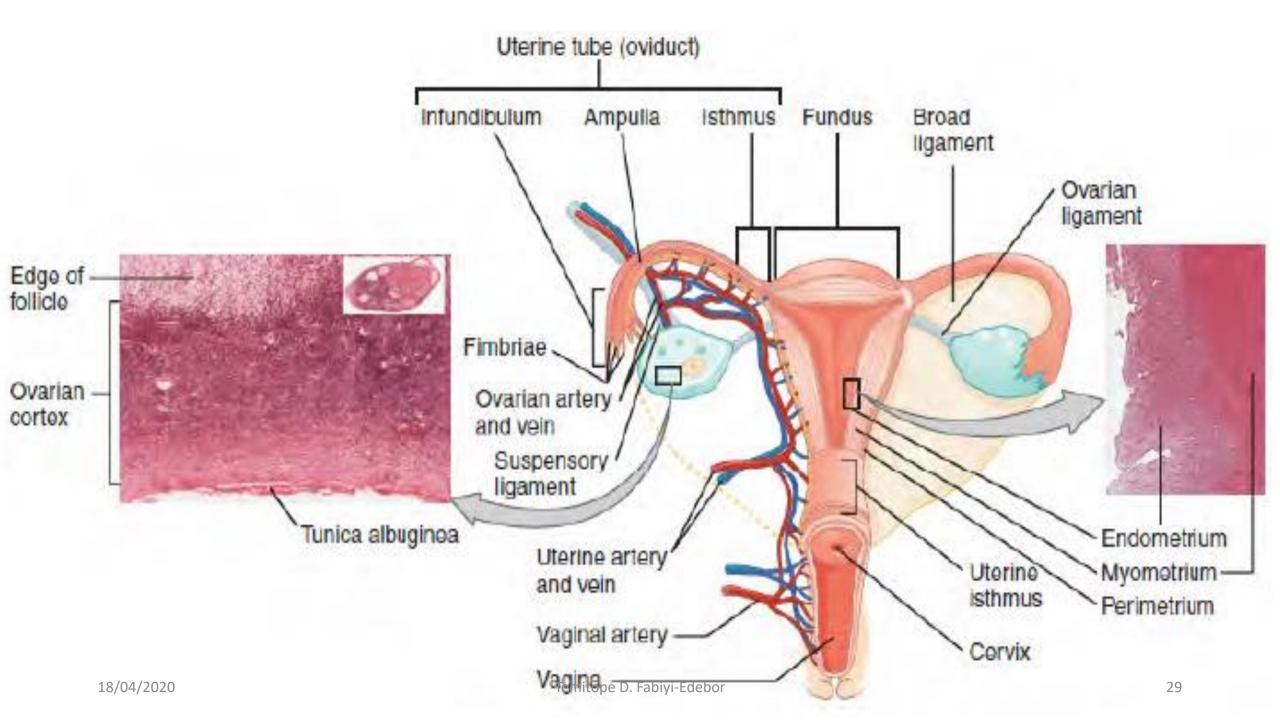

- The wall of the uterus is made up of three layers.
- The most superficial layer is the serous membrane, or perimetrium, which consists of epithelial tissue that covers the exterior portion of the uterus.
- The middle layer, or myometrium is a thick layer of smooth muscle responsible for uterine contractions.
- The innermost layer of or endometrium The endometrium contains a connective tissue lining, the lamina propria, which is covered by epithelial tissue that lines the lumen. Structurally, the endometrium consists of two layers: the stratum basalis and the stratum functionalis (the basal and functional layers).
- The stratum functionale, is supplied by long, coiled spiral arteries, the stratum basale, is supplied by short, straight basilar arteries.
- The stratum basalis layer does not shed during menses. In contrast, the thicker stratum functionalis layer contains the glandular portion of the lamina propria and the endothelial tissue that lines the uterine lumen. It is the stratum functionalis that grows and thickens in response to increased levels of estrogen and progesterone.
- And is shed when hormonal support for the endometrium is withdrawn

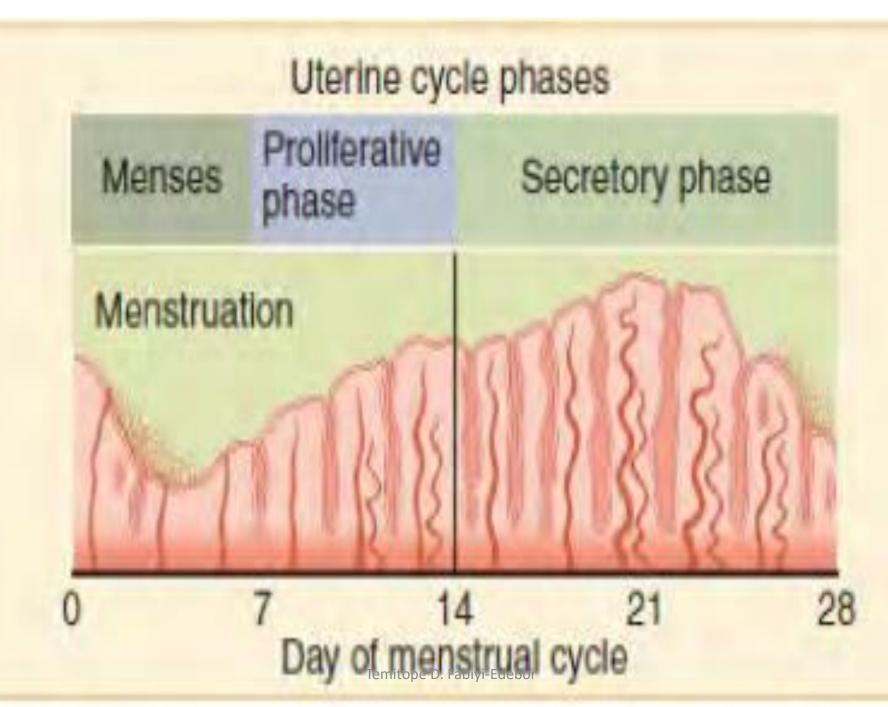

- Menstrual blood is predominantly arterial, with only 25% of the blood being of venous origin. It contains tissue debris, prostaglandins, and relatively large amounts of fibrinolysin from endometrial tissue. The fibrinolysin lyses clots, so that menstrual blood does not normally contain clots unless the flow is excessive.
- The usual duration of the menstrual flow is 3 to 5 days. Flows as short as 1 day and as long as 8 days can occur in normal women.
- The amount of blood lost may range normally from slight spotting to 80 mL; the average amount lost is 30 mL. Loss of more than 80 mL is abnormal.
- The amount of flow can be affected by the thickness of the endometrium, medication, and diseases that affect the clotting mechanism.
- The normal menstrual cycle is between 20-35 days averagely 28days.
- First Menses occurs at puberty and is called Menarche and ceases at menopause. Menstrual cycle could be ovulatory or anovulatory

OVARIAN CYCLE

- Primordial follicles
- Primary follicles
- Secondary (graafian) follicles
- Dominant (tertiary) follicle
- Atretic follicles
- Ovulating follicle
- Ovulation
- Corpus luteum
- (If no fertilization) Corpus haemorrhagicum and corpus albican
- (If fertilization occurs) Corpus luteum of pregnancy

tages of Folliculogenesis

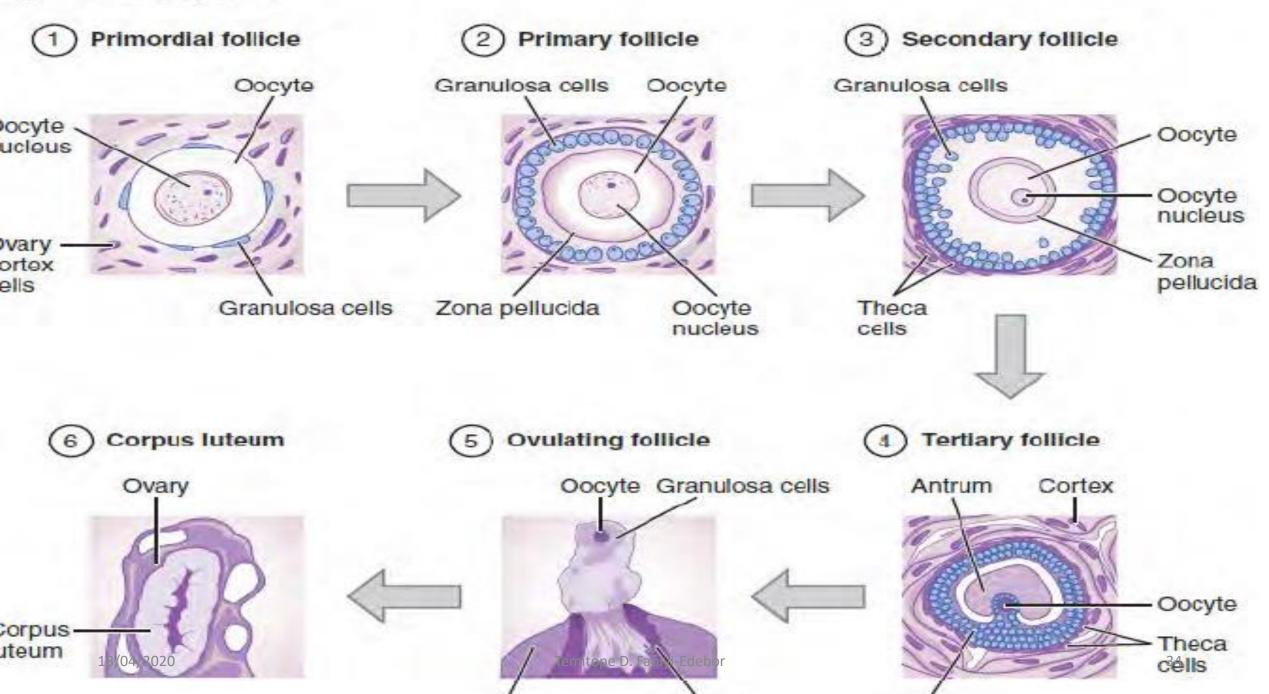

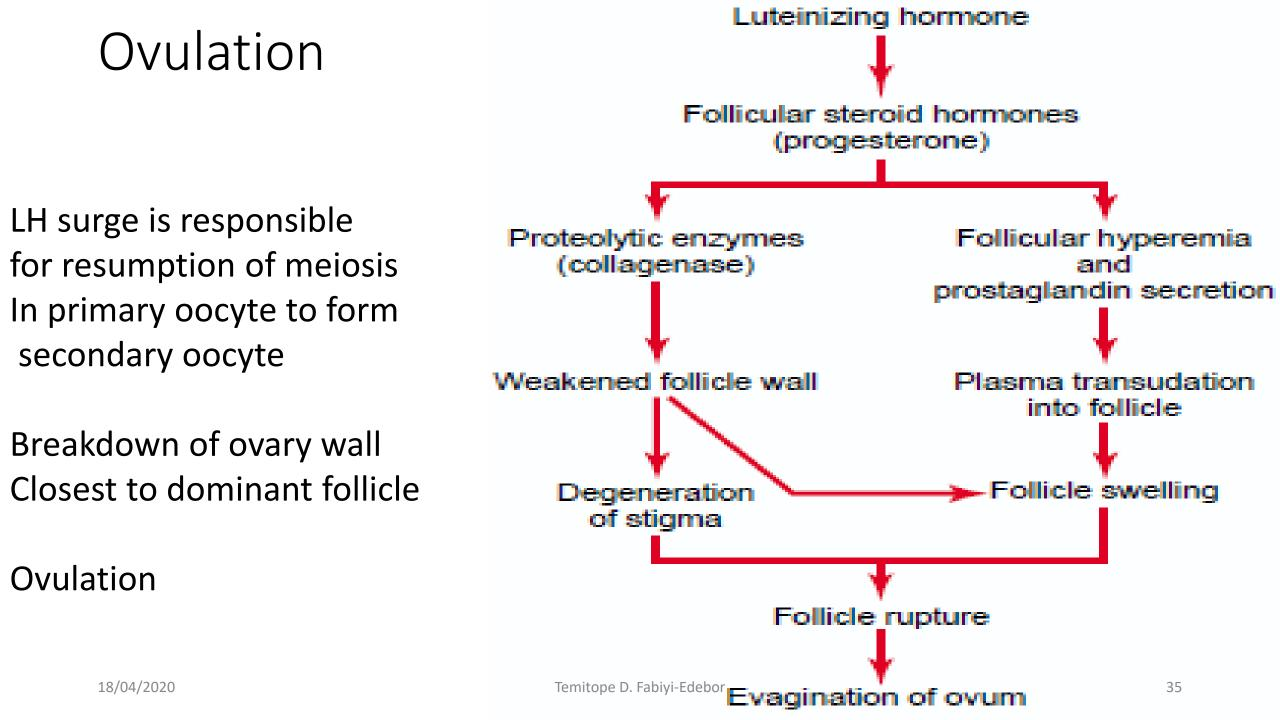

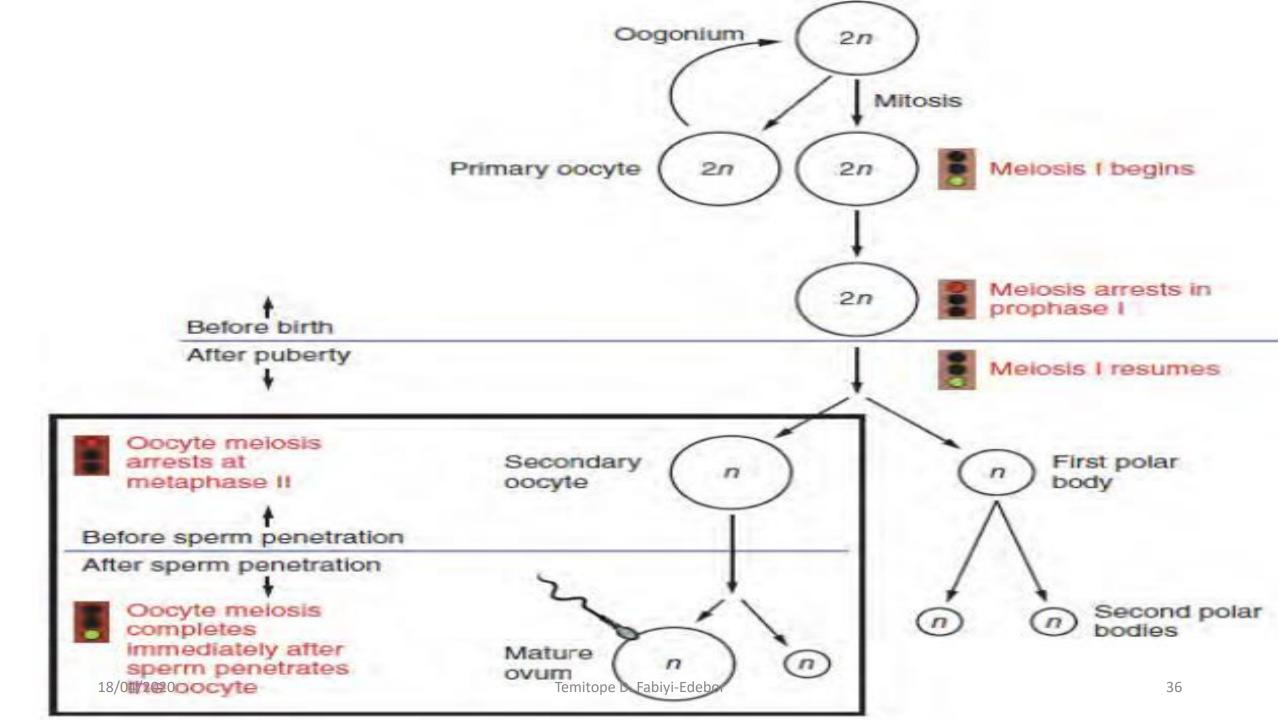

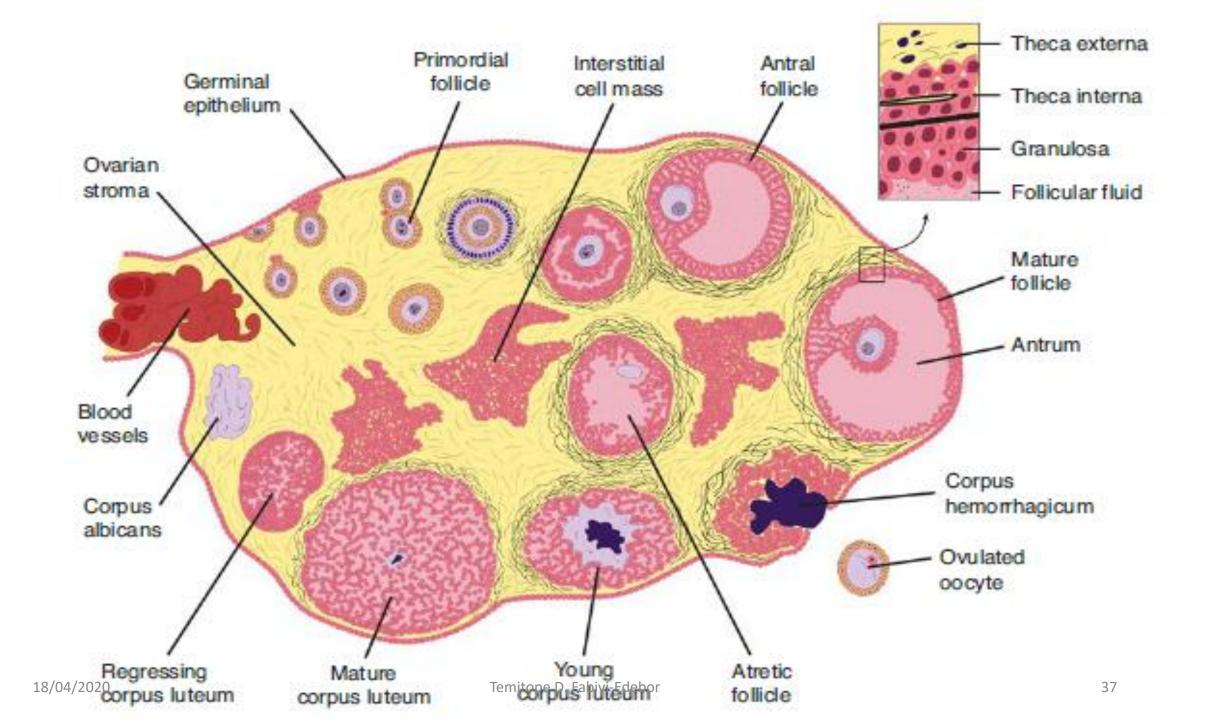

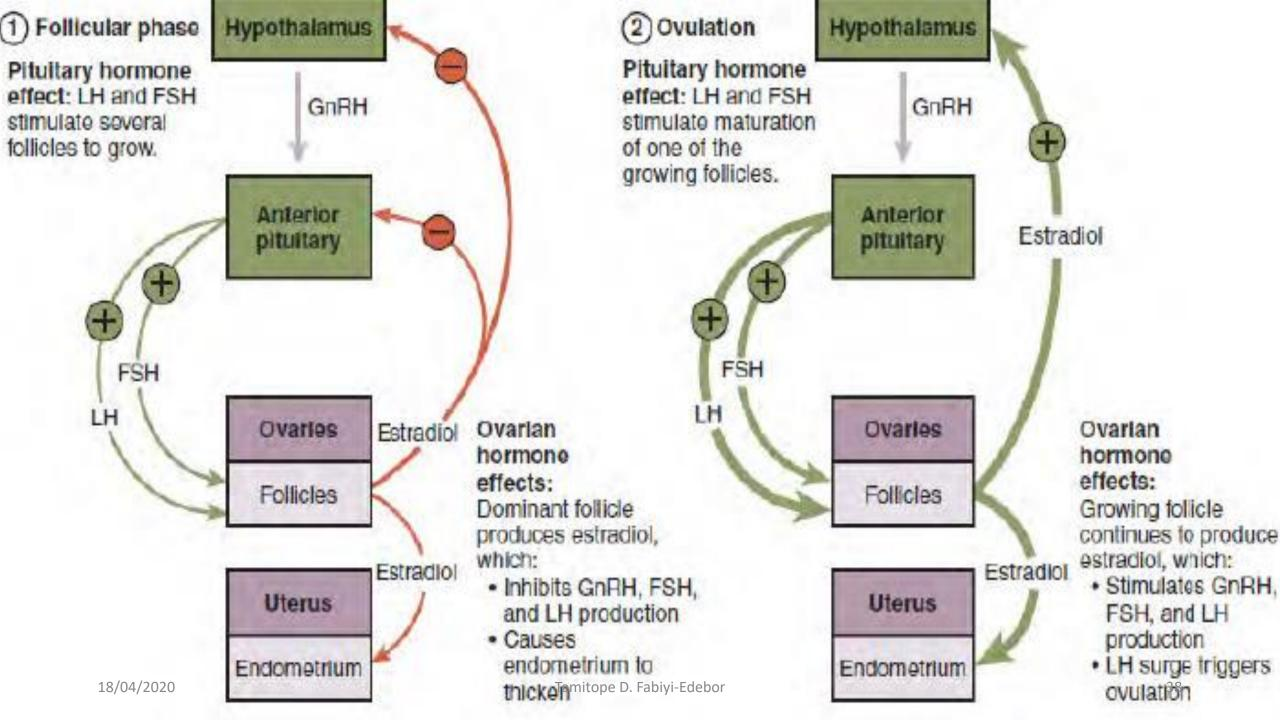

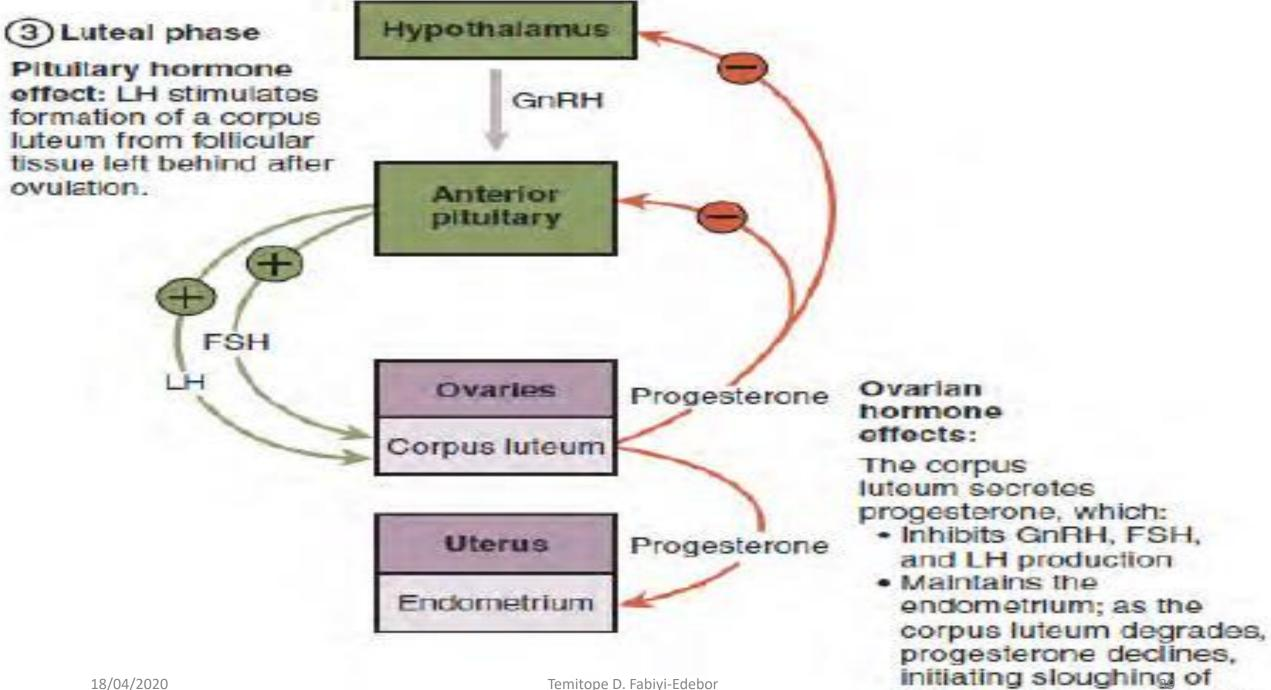

the stratum functionalis

Ovarian Hormones

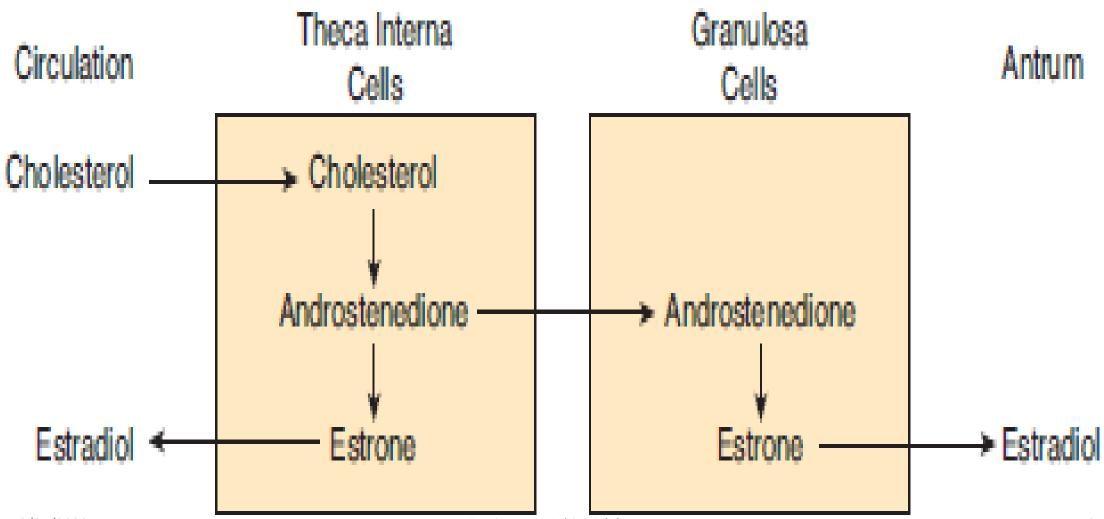

Temitope D. Fabiyi-Edebor

- Oestrogens 17β-estradiol, estrone, and estriol. They are C18 steroids secreted primarily by the granulosa cells of the ovarian follicles, the corpus luteum, and the placenta. Their biosynthesis depends on the enzyme aromatase (CYP19), which converts testosterone to estradiol and androstenedione to estrone.
- Theca interna cells have many LH receptors, and LH acts via cAMP to increase conversion of cholesterol to androstenedione. The theca interna cells supply androstenedione to the granulosa cells which make estradiol secreted into the follicular fluid.
- Granulosa cells have many FSH receptors, and FSH facilitates their secretion of estradiol by acting via cAMP to increase their aromatase activity. Mature granulosa cells also acquire LH receptors, and LH also stimulates estradiol production.
- Two percent of the circulating estradiol is free, and the remainder is bound to protein: 60% to albumin and 38% to the same gonadal steroid-binding globulin (GBG) that binds testosterone.⁴¹

Functions of oestrogen

- Growth of ovarian follicles
- Motility of uterine tubes, Uterine contractions and blood flow
- Feminizing hormone
- Breast growth, enlargement, ductal growth and areolar pigmentation
- Slight salt and water retension esp b4 menstruation
- Estrous behaviour and Increased libido
- Protein anabolism
- Bone growth and Epiphysial closure
- Post-coital contraception via interference with implantation and increased angiotensinogen secretion

Daily production rates of sex hormones in women at different stages of the menstrual cycle

Sex Sterolds	Early Follicular	Preovulatory	Midluteal
Progesterone (mg)	1.0	4.0	25.0
17-hydroxyprogesterone (mg)	0.5	4.0	4.0
Dehydroepiandrosterone (mg)	7.0	7.0	7.0
Androstenedione (mg)	2.6	4.7	3.4
Testosterone (µg)	144.0	171.0	126.0
Estrone (µg)	50.0	350.0	250.0
Estradiol (µg)	36.0 Temitope D. Fabiyi-Edebor	380.0	250.0

Progesterone

- Progesterone is a C21 steroid secreted by the corpus luteum, the placenta, and (in small amounts) the follicle.
- In women, the level is approximately 0.9 ng/mL (3 nmol/L) during the follicular phase of the menstrual cycle due to secretion of progesterone by cells in the ovarian follicles; theca cells provide pregnenolone to the granulosa cells, which convert it to progesterone. Late in the follicular phase, progesterone secretion begins to increase.
- During the luteal phase, the corpus luteum produces large quantities of progesterone thus plasma progesterone is markedly increased to a peak value of approximately 18 ng/mL (60 nmol/L)

Function of Progesterone

- Progesterone is responsible for the progestational changes in the endometrium and the cyclic changes in the cervix and vagina.
- It has an antiestrogenic effect on the myometrial cells, decreasing their excitability, their sensitivity to oxytocin, and their spontaneous electrical activity while increasing their membrane potential. It also decreases the number of estrogen receptors in the endometrium and increases the rate of conversion of 17β estradiol to less active estrogens.
- Breast Lobules and alveoli development. Secretion during lactation
- Thermogenic effect temperature rise during ovulation
- Stimulates respiration and reduces alveolar PCO2 during pregnancy and lactation
- Pregnancy hormone sustains pregnancy

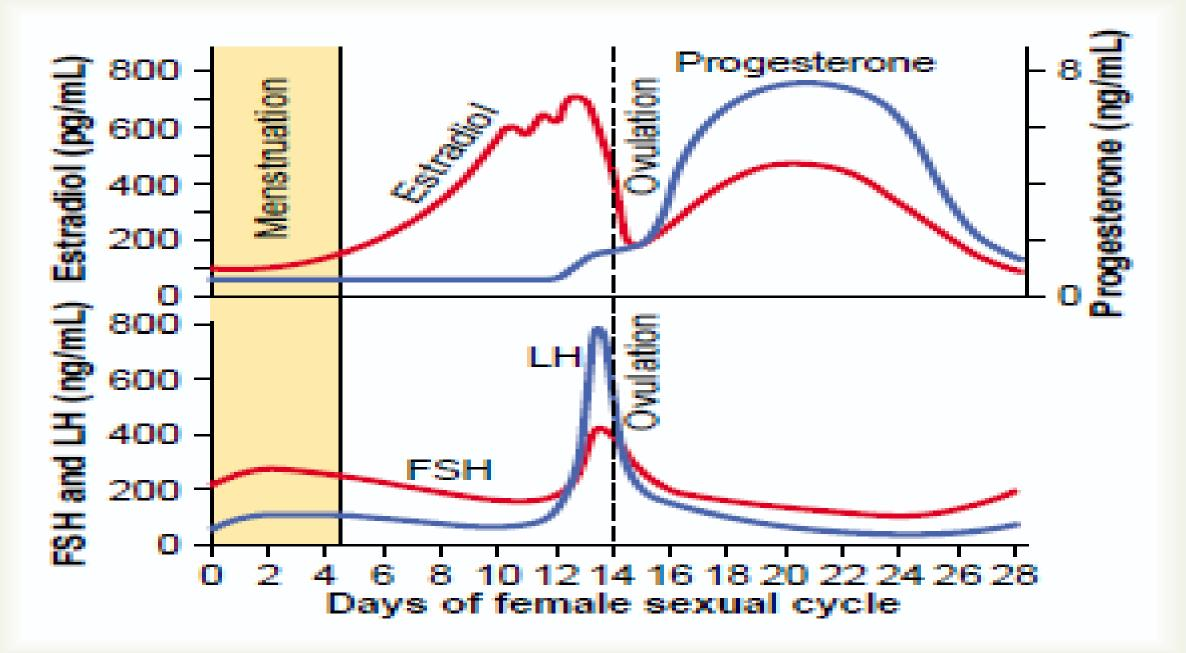

ASSIGNMENT

CYCLIC CHANGES IN THE CERVIX, VAGINA AND BREASTS

FERTILIZATION & PREGNANCY

Next class